# MEDIASTINAL THYMIC CYST IN A 50-YEAR-OLD MALE

Musfirah Siddique, Wajahat Javed Mirza, Nasir Khan\*, Shahida Majeed, Imran Khan

Rawalpindi Institute of Cardiology Rawalpindi Pakistan, \*Armed Forces Institute of Cardiology/National Institute of Heart Disease (AFIC/NIHD)/National University of Medical Sciences (NUMS) Rawalpindi Pakistan

#### **ABSTRACT**

Thymic CYSTs of the mediastinum are rare. It has been reported that their incidence is between 1 to 4.8%. They usually present as an asymptomatic mediastinal mass and are mostly found incidentally. This study reports a rare presentation of a mediastinal thymic CYST in a 50-year-old male, whose chronic right sided chest pain prompted him to visit a local hospital where his chest x-ray revealed a large mediastinal mass at the right cardiophrenic angle. His chest CT revealed a large multilocular hypodense cystic lesion that was resected completely by median sternotomy. On Histopathological examination, Hassals corpuscles confirmed the diagnosis of thymic CYST.

**Keywords:** Thymic CYST, Mediastinal, Incidence.

This is an Open Access article distributed under the terms of the Creative Commons Attribution License (http://creativecommons.org/licenses/by/4.0), which permits unrestricted use, distribution, and reproduction in any medium, provided the original work is properly cited.

#### INTRODUCTION

Thymic CYSTS comprise 1 to 4.8% of all the mediastinal CYSTs<sup>1</sup>. They are located in the anterior compartment in all age groups and are usually discovered incidentally on chest X-rayor during operation for some other reason<sup>2,4</sup>. They have been reported with a variety of neoplastic, autoimmune, and infectious conditions<sup>2</sup>. Although mediastinal thymic CYSTs are rarely symptomatic, dyspnea, cough and chest pain have been reported in some cases<sup>3</sup>. Thymic CYSTs are more prevalent in young and middle aged adults, and their origin could be congenital or acquired<sup>4</sup>. A surgical resection provided the histological diagnosis of a thymic CYST in the present case.

# **CASE REPORT**

A 50-year-old male, athlete, admitted to us with history of severe right sided chest pain associated with shortness of breath and heaviness in chest. He had no history of cough, hemoptysis, loss of weight, and fever. He had similar pain 7 months ago before admission for which he visited a local hospital and received intravenous (IV) non-steroidal anti-inflammatory drugs (NSAIDs). His physical examination and laboratory results were normal. His chest X-ray (fig-1a) was done at that hospital which showed large mediastinal

Correspondence: Dr Musfireh Siddiqeh, Dept of Cardiac Surgery, Rawalpindi Institute of Cardiology, Rawalpindi Pakistan mass with a sharp margin at the right cardiophrenic angle. During admission, his Computed Tomography (CT) scan of chest with IV contrast (fig-1b) was done that showed large, thin walled,

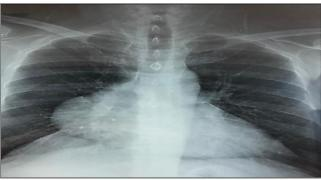

Figure-1a: Chest x-ray, showing a large lesion in the right anterior mediastinum.

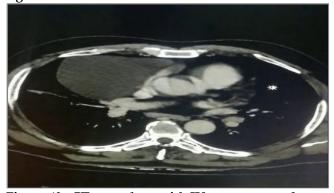

Figure-1b: CT-scan chest with IV contrast was done that showed large, thin walled, lobulated, fairly well defined hypodense cystic lesion without definite internal septation, calcification along the right cardiomediastinal border.

lobulated, fairly well defined hypodense cystic lesion without definite internal septation, calcification along the right cardio-mediastinal border occupying mostly right anterior cardiophrenic angle. The differential diagnosis included pleuropericardial CYST and bronchogenic CYST. Preoperative diagnosis of a large benign cystic tumor in the anterior mediastinum was made. It was noticed that during general anesthesia induction,

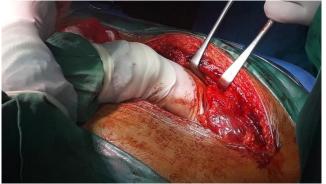

Figure-2a: Per-operatively a large, multilocular, CYST of  $10.1 \times 9.5 \times 8.4$  cm was observed loosely attached with pleura and pericardium, extending from suprasternal notch to right anterior cardiophrenic angle.

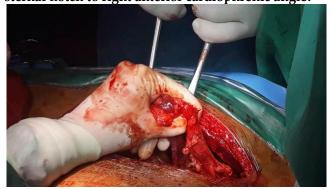

Figure-2b: Loose adhesions with pleura and pericardium were observed.

his central venous pressure (CVP) was high i.e. 15-20mmHg. He maintained his oxygen saturation at 90% with 100% FiO<sub>2</sub>. Median Sternotomy was done. Peroperatively a large, multilocular, CYST of 10.1 x 9.5 x 8.4 cm was observed loosely attached with pleura and pericardium, extending from suprasternal notch to right anterior cardiophrenic angle (fig-2a,b).

The CYST was resected completely and the leakage of the cystic fluid was avoided. It was also observed, that after the resection of the CYST, the patients CVP fell to 8-10mmHg. The surgical procedure was done carefully to avoid damage to mediastinal structures preserving the phrenic nerve. Around 300ml, straw yellow colored, fluid was drained and the mass measuring 7.0 x 7.0cm, weighing 45 grams was sent for histopathology (fig-2c), that revealed CYST wall lined by stratified squamous to glandular epithelium resting on thick fibrous tissue and thymic

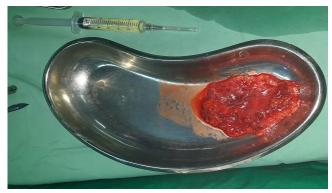

Figure-2c: Image showing the mass resected.

tissue. The thymic tissue showed Hassall's corpuscles confirming the diagnosis of thymic CYST.

The patient had respiratory discomfort during his postoperative course due to atelectatic right lung, however with chest physiotherapy his respiratory function improved. The patient was discharged on 5<sup>th</sup> post-operative day.

## **DISCUSSION**

Thymic CYSTs of the mediastinum are a rare finding, having an incidence of 1 to 4.8% of all the mediastinal masses and usually occur in anterior mediastinum<sup>5</sup>. Thymic CYSTs are either unilocular or multilocular. Unilocular CYSTs are congenital and derived from remnants of the third branchial pouch derived thymopharyngeal duct whereas multilocular CYSTs result from cystic degeneration of thymic hassals corpuscles<sup>6</sup>. They have either a neoplastic or an inflammatory aetiology<sup>7</sup> and per-op finding reveals multiple adhesions to surrounding structures8. Thymic CYSTs usually do not cause any symptoms and the patients are mostly asymptomatic, however chest pain, dyspnea, cough, dysphagia and voice hoarseness have also been reported in some instances9. Thymic CYSTs typically manifest on CT as unilocular or multilocular cystic masses, often with soft-tissue attenuation components. CT cannot be used to distinguish neoplastic from nonneoplastic soft-tissue components. It is however useful for preoperative diagnosis<sup>10</sup>. The chest CT is equal or superior to MRI in the diagnosis of anterior mediastinal masses11, and it is a reliable, cost-effective, diagnostic tool for thymic tumors according to the ESTS (European Society of Thoracic Surgeons) members<sup>12</sup>. It is generally accepted that symptomatic thymic CYSTs or those with progressive growth should undergo surgical resection. However, there is still controversy regarding the surgical indication for asymptomatic thymic CYST patients13. Rupture of a thymic CYST could lead to a pleural effusion, infection or hemorrhage in the thoracic cavity, and malignant transformation cannot be ruled out in some circumstances<sup>14</sup>.

# **CONCLUSION**

Mediastinal thymic CYSTs are rare but should be included in the differential diagnosis of mediastinal masses. Definitive diagnostic test for mediastinal thymic CYST is histopathologic examination. Surgery is the definitive treatment if the mass is symptomatic. Prognosis is excellent and no cases of recurrence have been reported.

### CONFLICT OF INTEREST

The authors declare that they have no conflict of interest.

# **REFERENCES**

1. Krech, WG, Storey, CF, Umiker, W. Thymic CYSTs: review of literature and report of two cases. J Thorac Cardiovasc Surg

- 1954; 27(5): 477-93.
- 2. Mlika M, Gattoufi W, Zribi H, Braham E, Marghli A, El Mezni F. A unilocular thymic CYST associated with true thymic hyperplasia: a challenging diagnosis especially in a child. Int Med Case Rep J 2015; 8(1): 215-18.
- Hsieh YY, Hsueh S, Hsueh C, Lin JN, Luo CC, Lai JY, et al. Pathological analysis of congenital cervical CYSTs in children: 20 years of experience at Chang Gung Memorial Hospital. Chang Gung Med J 2003; 26(2): 107-13.
- Shakerian B, Razavi N. Incidental thymic CYST in middle media stinum during emergency coronary artery bypass grafting: case report. Indian J Thorac Cardiovasc Surg 2018; 34(4): 500-01.
- Takeda S, Miyoshi S, Minami M, Ohta M, Masaoka A, Matsuda H. Clinical Spectrum of Mediastinal CYSTs. Chest 2003; 124(1): 125-32.
- Cigliano B, Baltogiannis N, Marco DM, Faviou E, Antoniou D, Luca UD, et al. Cervical thymic CYSTs. Pediatr Surg Int 2007; 23(12): 1219-25.
- Shields TW. Mesothelial and other less common CYSTs of the mediastinum. In: Shields TW, Lucicero J, Ponn RB, Rusch VW. General thoracic surgery Philadelphia: Lippincott Williams & Wilkins.
- Saito Y, Uragami T, Satake A, Yamakawa Y, Kasugai T. Multilocular thymic CYST. Kyobu geka Japanese J Thoracic Surg 2009; 62(3): 227-30.
- Hsieh YY, Hsueh S, Hsueh C, Lin JN, Luo CC, Lai JY, et al. Pathological analysis of congenital cervical CYSTs in children: 20 years of experience at Chang Gung Memorial Hospital. Chang Gung Med J 2003; 26(2): 107-13.
- 10. Choi YW, McAdams HP, Jeon SC, Hong EK, Kim YH, Im JG, et al. Idiopathic multilocular thymic CYST: CT features with clinical and histopathologic correlation. AJR Am J Roentgenol 2001; 177(4): 881-85.
- Tomiyama N, Honda O, Tsubamoto M, Inoue A, Sumikawa H, Kuriyama K, et al. Anterior mediastinal tumors: diagnostic accuracy of CT and MRI. Eur J Radiol 2009; 69(2): 280-88.
- 12. Ruffini E, Van Raemdonck D, Detterbeck F, Rocco G, Thomas P, Venuta F, et al. Management of thymic tumors: a survey of current practice among members of the european society of thoracic surgeons. J Thorac Oncol 2011; 6(3): 614-23.
- 13. Kent MS, Wang T, Gangadharan SP. What is the prevalence of a nontherapeutic thymectomy? Ann Thorac Surg 2014; 97(1): 276-82.
- Wang X, Chen K, Li X, Li Y, Yang F, Li J, Jiang G, Liu J, Wang J. Clinical features, diagnosis and thoracoscopic surgical treatment of thymic CYSTs. J Thorac Dis 2017; 9(12): 5203-211.