PATTERN OF FOREIGN BODIES AERO DIGESTIVETRACT-A SINGLE CENTRE STUDY

Maqbool Raza, Atif Rafique, Shahid Farooq Khattak, Farhan Majeed, Khalid Azam*, Ghulam Farid**

Combined Military Hospital Multan/National University of Medical Sciences (NUMS) Pakistan, *CMB Lahore Pakistan, **Combined Military Hospital Skardu/National University of Medical Sciences (NUMS) Pakistan

ABSTRACT

Objective: To find out the pattern of foreign bodies inhaled or ingested in a series of patients.

Study Design: Case series.

Place and Duration of Study: Ear, Nose and Throat (ENT) department, Pak Emirates Military Hospital (PEMH) Rawalpindi, Jan 2016 to Dec 2016.

Methodology: A total of 46 cases of foreign body upper aero digestive tract who presented in the ENT Department, PEMH Rawalpindi in 2016 were included in this study. Twenty eight cases were of foreign body esophagus and 18 were of foreign body airway. The age, gender, duration of foreign body lodgment, types of foreign body's physical signs and symptoms were recorded. Relevant radiographic studies were performed.

Results: Out of 46 patients of foreign body aero digestive tract 33 were males and 13 were females. The overall frequency of foreign bodies' upper aero digestive tract was 46 (0.14%) with 28 (0.08%) being foreign bodies esophagus and 18 (0.06%) foreign bodies airway. In 50% cases of bronchial foreign bodies were in age group 0-3 years. The most frequent foreign body in the esophagus was coin in 13(46.4%) followed by chicken bone 5 (17.8%) and fish bone 3 (10.7%). Peanuts, peas, and beans were predominant component of the airway foreign bodies constituting 6 (33.3%), 3 (16.6%) and 3 (16.6%) respective of the total. Most frequent sites of impaction of the foreign body were cervical esophagus 16 (34%), right main bronchus 11 (23.9%) and left main bronchus 3 (6.5%). Conclusion: Foreign body aero digestive tract is an uncommon but potentially life threatening presentation in

Conclusion: Foreign body aero digestive tract is an uncommon but potentially life threatening presentation in ENT practice. Prompt management includes high index of suspicion and investigation to reach definitive diagnosis followed by intervention.

Keywords: Aero digestive tract, Bronchus, Esophagus, Foreign body.

This is an Open Access article distributed under the terms of the Creative Commons Attribution License (http://creativecommons.org/licenses/by/4.0), which permits unrestricted use, distribution, and reproduction in any medium, provided the original work is properly cited.

INRODUCTION

Aero digestive tract foreign bodies are important causes of morbidity and mortality in two extremes of life¹. Case description of foreign bodies in the upper aero digestive tract is abundant². Ingestion and aspiration of foreign bodies occur most commonly in children's population younger than 3 years of age³. In most instances a causal relationship is established whereby a history of foreign body is followed by the acute onset of symptoms⁴. Symptoms include choking, gagging, coughing, wheeze, hoarseness, stridor, dyspnea, cyanosis, hemoptysis, aphonia, odynophagia, excessive drooling, or subjective feeling of the presence of a foreign substance⁵. A triad of

Correspondence: Dr Maqbool Raza, Associate Professor, ENT Department, CMH Multan Pakistan

Received: 07 Sep 2020; revised received: 09 Oct 2020; accepted: 29 Oct 2020

symptoms of coughing, choking and wheeze is present in over 90% patients of foreign body aspiration. Foreign body in aero digestive tract, whether by impaction causing airway obstruction or by penetrating sharp inorganic objects, can be life threatening particularly in children⁶.

Diagnosis of foreign body is usually clear and history is available in most of the cases but it can be difficult in some cases and especially in foreign body bronchus, which at times presents as pneumonia or other chest infections. History and radiographic investigations are helpful in most of the cases. Metal detectors have been used to detect metallic foreign bodies⁷. If X-ray and barium studies fail, CT scan may demonstrate small calcified esophageal foreign body. MRI is also being used especially for diagnosis of peanut inhalation⁸.

Organic foreign bodies, in addition, elicit a lipoid reaction that rapidly progress to lipoid pneumonitis⁹. Prompt removal of offending foreign body is mandatory to save life of the patient. Treatment of foreign body aero digestive tract is removal¹⁰.

This study was carried out in the ENT department of Pak Emirates Military Hospital Rawalpindi from Jan 2016- Dec 2016 to find out frequency and types of foreign bodies inhaled or ingested in a series of patients in our society. Total number of patients who reported in ENT OPD of PEMH Rawalpindi during this period was 31,450 and out of these 46 was of foreign body aero digestive tract. Out of 46, 28 cases 28 were of foreign body esophagus and 18 of foreign body airway respectively. This study highlights various groups affected regarding age and gender. Data regarding duration of lodgment, availability of history and types of foreign bodies is also highlighted. Findings on meticulous physical examination, relevant investigations done and operative procedure carried out are also mentioned.

METHODOLOGY

Consecutive cases of foreign body in the upper aero digestive tract from Jan 2016 Dec 2016 who reported to ENT department of PEMH Rawalpindi at any hour of the day were included in the study. They included patients from all age groups and both gender. An informed consent was obtained for inclusion in the study. However, patients in whom definitive diagnosis was not established were excluded. Permission was obtained from hospital ethical review board. An effort was made to elicit adequate history and perform physical examination; all possible investigations which could help in the diagnosis were carried out. Various investigations carried out to get the diagnosis or to confirm it were X-ray neck Anteroposterior/Lateral view, X-Ray Abdomen plain film, Barium meal, Barium swallow. Most of the time diagnosis was clear with these investigations and other investigations like, esophagograms, bronchogram, Xeroradiography, fluoroscopy, CT Scan, MRI were not carried out in any of these cases. A detailed clinical assessment carried out including symptoms and signs before going for treatment of the patients. Data was analyzed using Statistical-Package for Social-Sciences-21. Descriptive analysis was done to determine percentage of prevailing study variables as well range of age and male to female ratio was calculated. Microsoft office 2010 was used for constructing charts and tables.

RESULTS

Total number of patients reported to ENT OPD during the period was 31,450. Out of these 46 cases were of foreign body aero digestive tract. Out of these 33 were males and 13 were females (M:F = 2.5:1). The age range was 1-72 years. Twenty eight cases were of foreign body esophagus and 18 cases were of foreign body airway. In

Table-I: Age groups presentation in foreign bodies in aero digestive tract.

Age in	Cases	
Years	Esophageal n (%)	Bronchial n (%)
0 -3	8 (28.5%)	9 (50%)
4-6	6 (21.42%)	4 (22.2%)
7-20	4 (14.2%)	3 (16.7%)
21-40	2 (7.14%)	1 (5.6%)
40-60	3 (10.7%)	1 (5.6%)
>60	5 (17.8%)	-
Total	28 (100%)	18 (100%)

Table-II: Time of presentation.

Time of	Cases	
Presentation	Esophagusn (%)	Airway n (%)
0-4 hours	12 (42.9%)	6 (33.3%)
5-24 hours	13 (46.4%)	4 (22.2%)
days	3 (10.7%)	3 (16.7%)
>7 days	-	1 (5.6%)
No history	=	4 (22.2%)
total	28 (100%)	18 (100%)

cases of foreign body esophagus 16 cases (57.1%) were asymptomatic, 2 patient had dysphagia (7.1%), 5 patients had pain (17.9%) and 5 patients came with pain and dysphagia (17.9%). In cases of foreign body airway various signs recorded were dyspnea, choking, cough, fever or pneumonia like picture. Sign could be elicited in 37 (80.4%) of cases and in 9 (19.6%) cases no signs

could be elicited. The overall frequency of foreign bodies aero digestive tract was 46 (0.14%) with 28 (0.08%) being foreign bodies esophagus and 18 (0.06%) foreign bodies airway. Nine (50%) of cases of bronchial foreign body were in the age group 0-3 years (table-I).

Foreign body removal was undertaken under general anesthesia in 39 (87.7%) cases from upper aero digestive tract. Peanuts, peas and beans were the predominant component of the airway foreign bodies constituting 6 (33.3%), 3 (16.6%) and 3 (16.6%) respectively of the total 18 cases as shown in fig-1. The most frequent foreign body found in the esophagus was coin in 13

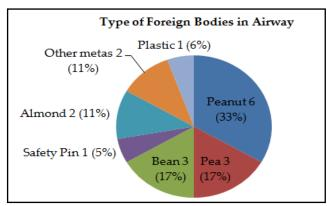

Figure-1: Types of foreign bodies airway.

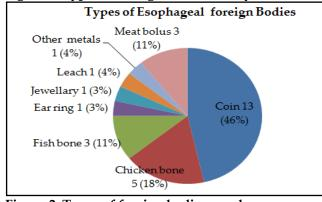

Figure-2: Types of foreign bodies esophagus.

(46.4%) followed by chicken bone 5 (17.8%) and fish bone 3 (10.7%) as shown in fig-2. Others were ear rings and jewelry, leach and other metallic objects. The most frequent sites of impaction of the foreign body were cervical esophagus 16 (34%). Right main bronchus 23.9% and left main bronchus 3 (6.5%). In all other sites the presence

of foreign body impaction was less than 5% in each site.

There was varied pattern of presentation after inhalation/ingestion of foreign bodies. Presentation to ENT department varied from within first 4 hours to more than one week. Most of esophageal foreign bodies 13 (46.4%) presented between 5 hours to 24 hours after history of ingestion. Whereas most of inhaled foreign bodies presented within first 4 hours and even 4 (22.2%) presented with no history and foreign bodies were found only on investigations as mentioned in table-II.

DISCUSSION

Presumptive diagnosis of foreign bodies in upper aero digestive tract is readily apparent; complications are the exceptions rather than the rule. After initial expression of the acute symptoms, a period of quiescence follows during which little or no evidence of problem is manifest¹¹. In most instances, a causal relationship is established whereby a history of foreign body is followed by acute onset of symptoms. Symptoms can vary greatly but usually include one or more of following: choking, gagging, coughing, wheeze, hoarseness, stridor, dyspnea, cyanosis, hemoptysis, aphonia, odynophagia, excessive drooling, or subjective feeling of presence of foreign substance. After an initial expression of the acute symptoms, a period of quiescence follows during which little or no evidence of problem is manifest12.

A variety of foreign bodies have been extracted from the aero digestive tract. Commonest foreign bodies reported in the literature are coins, bone pieces, meat bolus, dentures, and glass balls¹³. Coin is the most frequently reported foreign body in the literature and Canadian dollar coins has presented another hazard for children¹⁴. In a study carried by Hussain *et al*¹⁵, coins constituted 55.6% of all foreign bodies in upper aero digestive tract whereas in another study done by Elhamady *et al*¹⁶, coins were the most common 37% of ingested foreign body. In our study, coin constituted almost 46% of the foreign body eso-

phagus which is in line with already published studies. A common belief exists that those patients who wear false teeth are more likely to present with an impacted swallowed foreign body than those with a normal dentition and a study conducted by Okhakhu *et al*¹⁷, found that dentures were the most common foreign body in aero digestive tract in old people. A study of 65 patients in UK showed that there were no statistically significant differences between this group and patient with normal dentition¹⁸. Unusual foreign bodies like cockroach and broken tracheostomy tube have also been found in aero digestive tract¹.

In a study carried out by Okhakhu at *et al*¹⁷, male to female ratio of 1.8:1 was reported and commonest age groupaffected was between 0 to 4 years. In our study, esophageal foreign bodies are common at age 0-3 year; next common age group is 4-6 years. Commonest age group for bronchial foreign body is found to be between 0-3 years and male to female ratio was 2.5:1. The commonest foreign body in bronchus was peanut. Our study is in agreement with other studies published on the subject that the most common site of enlodgement of foreign body is right main bronchus in airways²¹, and upper end of the esophagus in digestive tract²².

Pediatric tracheobronchial foreign bodies remain a significant cause of childhood morbidity and mortality²³. Because physician do not always obtain a history of aspiration, and because the signs and symptoms are nonspecific, diagnosis may be delayed, which increase the risk of complications when the foreign body is removed²⁴. Recent advances in bronchoscopic equipment and techniques have made removal of foreign body safer and more successful. Education of pa-rents, child care providers and medical personnel can reduce morbidity and mortality due to foreign body aero digestive tract ².

CONCLUSION

Foreign body aero digestive tract is an uncommon but potentially life threatening presentation in ENT practice. Prompt management

includes high index of suspicion and investigation to reach definitive diagnosis followed by intervention.

CONFLICT OF INTEREST

This study has no conflict of interest to be declared by any author.

REFERENCES

- Patel PB, Shapiro NL. Portable, non-powered, suction-generating device for management of life-threatening aerodigestive tract foreign bodies: Novel prototype and literature review. Int J Pediatr Otorhinolaryngol 2019; 118(1): 31-35.
- Tripuraneni SC, Priyadarshni N, Venkataratnam R, Rajanikanth K, Naveen R. Bilateral foreign body bronchus. Ind J Otolaryngol Head Neck Surg 2019; 71(Suppl-1): 400-05.
- 3. Klein A, Ovnat-Tamir S, Marom T, Gluck O, Rabinovics N, Shemesh S. Fish Bone foreign body: the role of imaging. Int Arch Otorhinolaryngol 2019; 23(1): 110-15.
- Dutta S, Haldar D, Aggarwal N, Panja T, Ghosh T, Sinha R. Pediatric otolaryngological emergency: an experience from a tertiary care teaching institution at Kolkata, India. Ind J Otolaryngol Head Neck Surg 2018; 70(4): 490-94.
- Jahshan F, Sela E, Layous E, Levy E, Assadi N, Shilo E, et al. Clinical criteria for CT scan evaluation of upper digestive tract fishbone. Laryngoscope 2018; 128(11): 2467-72.
- Ballivet-de-Régloix S, Crambert A, Maurin O, Bonfort G, Marty S. Fishbones in the upper aerodigestive tract: a review of 24 cases of adult patients. Iran J Otorhinolaryngol 2017; 29(93): 215-19.
- Adsumilli G, Pol R, Yelamali B, Vanaki RN, Badakali AV. Clinical spectrum and therapeutic challenges of foreign body aspiration in children: an observational study. J Pediatr Critical Care 2017; 4(4): 1-6.
- Qureshi TA, Awan MS, Hussain M, Wasif M. Effectiveness of plain X-ray in detection of fish and chicken bone foreign body in upper aerodigestive tract. J Pak Med Assoc 2017; 67(4): 544-47.
- 9. Berdan EA, Sato TT. Pediatric Airway and Esophageal Foreign Bodies. Surg Clin North Am 2017; 97(1): 85-91.
- Eliason MJ, Melzer JM, Winters JR, Gallagher TQ. Identifying predictive factors for long-term complications following button battery impactions: A case series and literature review. Int J Pediatr Otorhinolaryngol 2016; 87(1): 198-02.
- 11. Di Marco CJ, Mauer TP, Reinhard RN. Airway foreign bodies: a diagnostic challenge. J Am Osteopath Assoc 1991; 91(5): 481-86.
- 12. Webb WA. Management of foreign bodies of the upper gastrointestinal tract: update. Gastrointest Endosc 1995; 41(1): 39-51.
- Jafari SA, Khalesi M, Partovi S, Kiani MA, Abanchian H. Ingested foreign bodies removed by flexible endoscopy in patients: A 10 year retrospective study. Iran J Otorhinolarngol 2014; 26(76): 175-79
- Schloss MD, Terraza O. Introduction of a Canadian dollar coin has created a new health hazard for children. J Otolaryngol 1993; 22(6): 428-30.
- 15. Hussain G, Iqbal M, Hussain M, Ali S. Esophageal foreign bodies: an experience with rigid esophagoscope. Gomal J Med Scien 2010; 8(2): 218-20.
- Elhamady HA, Gaafar AH, Baess AI, Hammad SW. Incidence, patterns and different modalities in extraction of aero-digestive tract foreign bodies in patients attending Alexandria Main University Hospital. J Egypt Soc of Cardio-Thoracic Surg 2017; 25(2): 154-62.

- Okhakhu AL, Onyeagwara NC. Aerodigestives foreign bodies: Clinical profile and management. Port Harcourt Med J 2018; 12(1): 37.
- Parker AJ, Yardley MP, Owen GO. Dental Prostheses and the Impacted Swallowed Foreign Bodies. J Otolaryngol 1993; 22(6): 428-30.
- Gokhale AG, Rajagopal P. Cockroach in right main bronchus an unusual foreign body. Ind J Chest Dis Allied Sci 1992; 34(2): 103-05
- Malhotra B, Kallan BM. An unusual Foreign Body in tracheobronchial tree: removed by fiber optic bronchoscope. Ind J Chest Dis Allied Sci 1993; 35(2): 85-88.
- 21. Rijal AS, Joshi RR, Dhungana A, Rijal P. Types of foreign bodies

- in the Ear, Nose and aero digestive tract. Nepal Med Coll J 2017; 19(2): 70-74.
- 22. Rashid D, Ahmed B, Mohammad S, Hydri AS, Anwar K. Foreign Body; Tracheobronchial Tree Pak Arm For Med J 1999; 49(2): 114-16.
- Ros SP; Cetta F. Mental detectors; an alternative approach to the evaluation of coin ingestion in children?. Pediatr Emerg Care 1992; 8(3): 134-36.
- Braverman I, Gomori JM, Polv O, Saah D. The role of CT imaging in the evaluation of cervical esophageal foreign bodies. J Otolaryngol 1993; 22(4): 311-14.
- 25. Asghar RM, Chaudhary A, Riaz S, Obaid A. Foreign Body inhalation in Children. J Rawal Med Coll 2003; 7(1): 24-26.

.....