# Vanishing White Matter Disease: A Case Report and Review of Literature

## Sana Ali, Muhammad Sohaib Nadeem\*, Amir Shabab\*\*, Ujala Ali\*\*\*

Department of Radiology, Jinnah Hospital Lahore, Pakistan, \*Department of Clinical Oncology, Combined Military Hospital/National University of Medical Sciences (NUMS) Rawalpindi Pakistan, \*\*Department of Orthopaeds, Jinnah Hospital Lahore, Pakistan, \*\*\*Department of Physiology, National University of Medical Sciences (NUMS) Rawalpindi Pakistan

### ABSTRACT

Vanishing white matter disease is an autosomal recessive hereditary condition of brain. It may have variable phenotypic presentations but is more frequently encountered in younger age group. It is characterized by progressive encephalopathy and episodic neurological decline with predominant feature of cerebellar ataxia. Initial symptoms are preceded by a history of minor trauma, infection or stress. We present here a classic case of vanishing white matter disease diagnosed on Magnetic Resonance Imaging, documented in a four-year-old girl who presented with gait disturbance and progressive neurological deficits following a fall from bike.

**Keywords:** Childhood Ataxia with Central Hypomyelination (CACH), Fluid-Attenuated Inversion Recovery (FLAIR), Hypomyelination, Leukoencephalopathies.

How to Cite This Article: Ali S, Nadeem MS, Shabab A, Ali U. Vanishing White Matter Disease: A Case Report and Review of Literature. Pak Armed Forces Med J 2025; 75(2): 424-425. DOI: <u>https://doi.org/10.51253/pafmj.v75i2.7991</u>

This is an Open Access article distributed under the terms of the Creative Commons Attribution License (https://creativecommons.org/licenses/by-nc/4.0/), which permits unrestricted use, distribution, and reproduction in any medium, provided the original work is properly cited.

## INTRODUCTION

Vanishing white matter disease (VWM) also named as Childhood ataxia with central hypomyelination (CACH) is a rare entity described for the first time in 1997. It is considered an autosomal recessive disease; however dominant forms have also been reported. It is typically associated with eIF2B gene mutation involved in protein synthesis.<sup>1,2</sup> Age of onset of the disorder and its clinical severity have an inverse relationship with the severity of presentation observed in younger patients.<sup>3,4</sup> The most common form has its onset between 2 to 6 years of age, with progress in disease finally culminating in demise within a few years. However, the pattern of disease progression demonstrates significant variation, with patients either succumbing to symptoms within one to five years of onset, or a slow chronic course.6 The typical presentation is of progressive motor dysfunction with hallmark cerebellar ataxia along with mild mental deterioration and cognitive impairment. Epilepsy, though infrequent, but may also be observed.

## **CASE REPORT**

A four-year-old girl presented to neurosurgery department with progressive gait disturbance following fall from bike. The child had normal motor and intellectual development prior to the accident.

**Correspondence: Dr Muhammad Sohaib Nadeem,** Department of Radiology, Jinnah Hospital Lahore, Pakistan *Received: 07 Jan 2022; revision received: 15 Dec 2022; accepted: 30 Dec 2022*  Initially, post traumatic neuropathy was suspected, however episodic progression of her symptoms in the form of severe imbalance and ataxia, along with new onset seizures suggested otherwise. Her neurophysician advised an MRI evaluation. MRI revealed bilateral symmetrical T2Wi white matter hyperintensities appearing hypointense on Fluid-Recovery Inversion (FLAIR) with Attenuated subsequent cavitation at places. There was involvement of corpus callosum with relative sparing of its outer rim. U fibers and internal capsule also appeared to have been spared bilaterally. The fore documented MRI features (Figure) and clinical presentation of progressive neurological deterioration following minor trauma with hallmark of cerebellar ataxia and cognitive impairment led to the diagnosis of Vanishing White Matter Disease.

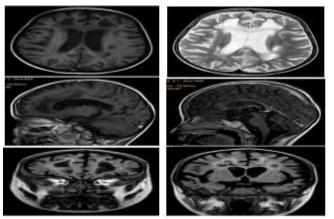

Figure: MRI features of the Patient

# DISCUSSION

Vanishing White Matter disease also known as Childhood Ataxia with Central Hypomyelination (CACH) is an autosomal recessive disorder of cerebral white matter. It is also called 'Myelinopathia Centralis Diffusa' or an 'eIF2B-related disorder.' It is more common in younger patients with disease severity directly related to age of onset. Symptoms are therefore, more severe in younger patients. Four types have been described, with the classic form observed between 2 to 6 years of age. Patients present with acute onset neurological symptoms following head trauma, infection, stress or even fright. Cerebellar ataxia is hallmark with cognitive and motor impairment that worsens overtime, with aggravation following the fore-described triggers, eventually resulting in death. Along with white matter T2Wi and FLAIR hyperintensities with cavitation, Cerebellar vermis is also involved with variable atrophy.7,8 Disease diagnosis is based on clinical findings, history and classic MRI features with MRI demonstrating significant sensitivity and specificity. Unfortunately no treatment is available for this condition. A diagnostic criterion has been established including clinical data, history and MRI features of disease, all of which should be present for the diagnosis to be established.<sup>7,9</sup>

Normal psychomotor development prior to disease onset. Onset of disease in childhood with episodic neurological deterioration and chronic progressive course. Disease progression however, has been observed to demonstrate marked variability. Neurologic signs including cerebellar ataxia. spasticity, epileptic attacks (infrequent) and optic atrophy (infrequent), disproportionate involvement of motor functions.<sup>10</sup> MRI is fundamental in diagnosis, demonstrating bilateral symmetrical white matter T2 and FLAIR hyperintensities similar to CSF with subsequent cavitation.

### Conflict of Interest: None.

Funding Source: None.

### **Authors Contribution**

Following authors have made substantial contributions to the manuscript as under:

SA & MSN: Conception, study design, drafting the manuscript, approval of the final version to be published.

AS & UA: Data acquisition, data analysis, data interpretation, critical review, approval of the final version to be published.

Authors agree to be accountable for all aspects of the work in ensuring that questions related to the accuracy or integrity of any part of the work are appropriately investigated and resolved.

### REFERENCES

- Leegwater PA, Vermeulen G, Könst AA, Naidu S, Mulders J, Visser A, et al. Lemmers RJ. Subunits of the translation initiation factor eIF2B are mutant in leukoencephalopathy with vanishing white matter. Nat Genet 2001; 29(4): 383-388. https://doi.org/10.1038/ng764
- Van Der Knaap MS, Leegwater PA, Könst AA, Visser A, Naidu S, Oudejans CB, et al. Mutations in each of the five subunits of translation initiation factor eIF2B can cause leukoencephalopathy with vanishing white matter. Ann Neurol 2002; 51(2): 264-270. https://doi.org/10.1002/ana.10112
- Van der Lei HD, Van Berkel CG, Van Wieringen WN, Brenner C, Feigenbaum A, Mercimek-Mahmutoglu S, et al. Genotypephenotype correlation in vanishing white matter disease. Neurology 2010; 75(17): 1555-1559. https://doi.org/10.1212/WNL.0b013e3181f962ae
- Güngör G, Güngör O, Çakmaklı S, Maraş H, İnce H, Yeşil G, et al. Vanishing white matter disease with different faces. Childs Nerv Syst 2020; 36: 353-361. https://doi.org/10.1007/s00381-019-04334-6
- Senol U, Haspolat S, Karaali K. MR imaging of vanishing white matter. Am J Roentgenol 2000; 175(3): 826-828. https://doi.org/10.2214/ajr.175.3.1750826
- Jouvent E, Alili N, Hervé D, Chabriat H. Vanishing white matter hyperintensities in CADASIL: a case report with insight into disease mechanisms. J Alzheimers Dis 2020; 78(3): 907-910. https://doi.org/10.3233/JAD-201086
- Terumitsu-Tsujita M, Kitaura H, Miura I, Kiyama Y, Goto F, Muraki Y, et al. Glial pathology in a novel spontaneous mutant mouse of the Eif2b5 gene: a vanishing white matter disease model. J Neurochem 2020; 154(1): 25-40. <u>https://doi.org/10.1111/jnc.14887</u>
- Keefe MD, Soderholm HE, Shih HY, Stevenson TJ, Glaittli KA, Bowles DM, et al. Vanishing white matter disease expression of truncated EIF2B5 activates induced stress response. Elife 2020; 9: e56319. https://doi.org/10.7554/eLife.56319
- Navya B, Kondle VK, Uppal K. A case report of leukoencephalopathy with vanishing white matter disease. Int J Contemp Pediatr 2020; 7(1): 1438. <u>http://dx.doi.org/10.18203/2349-3291.ijcp20202163</u>

.....